MACHAVARAPU VIMOCHINI 24/09/2024 12:42:30

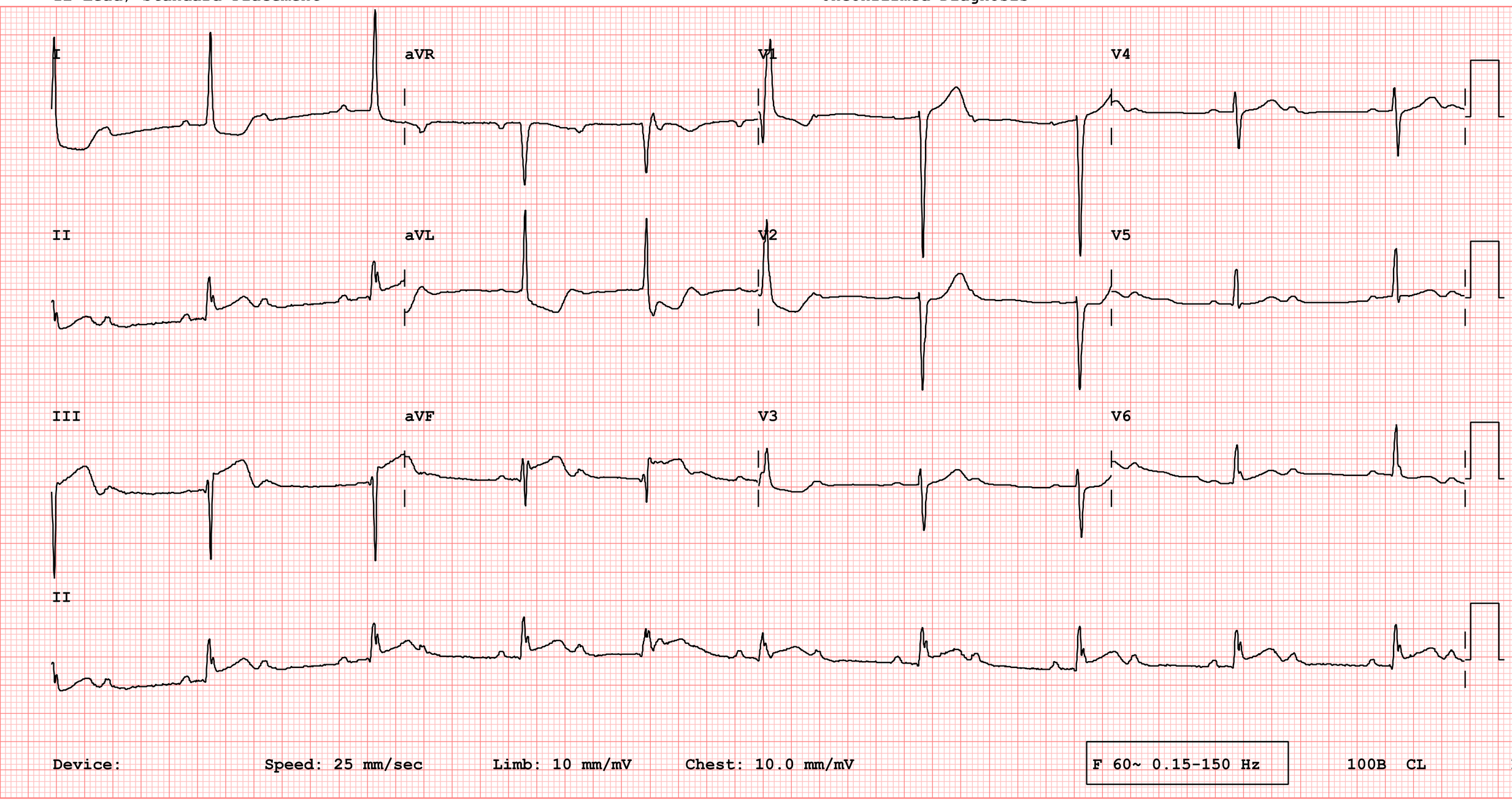
60 Years Female SRINIVASA HEART CENTRE,HNK,WGL.

Rate	54	. SINUS RHYTHM.....normal P axis, V-rate 50- 99
RR	1111	. PAIRED VENTRICULAR PREMATURE COMPLEXES.....sequence of 2 V complexes
PR	173	. LVH WITH SECONDARY REPOLARIZATION ABNORMALITY.....multi-LVH criteria, abnrm ST-T
QRSD	86	. INFERIOR INFARCT, ACUTE (RCA).....ST>0.10mV in III > II
QT	373	. ANTERIOR Q WAVES, POSSIBLY DUE TO LVH.....Q >30mS, V1 V2 & LVH
QTcB	354	. PROBABLE RV INVOLVEMENT, SUGGEST RECORDING RIGHT PRECORDIAL LEADS
QTcF	360	. BASELINE WANDER IN LEAD(S) V2,V3,V4,V6
--AXIS--		
P	58	
QRS	9	
T	111	

- ABNORMAL ECG -

>>> Acute MI <<<

12 Lead; Standard Placement Unconfirmed Diagnosis



Device: Speed: 25 mm/sec Limb: 10 mm/mV Chest: 10.0 mm/mV F 60~ 0.15-150 Hz 100B CL P?